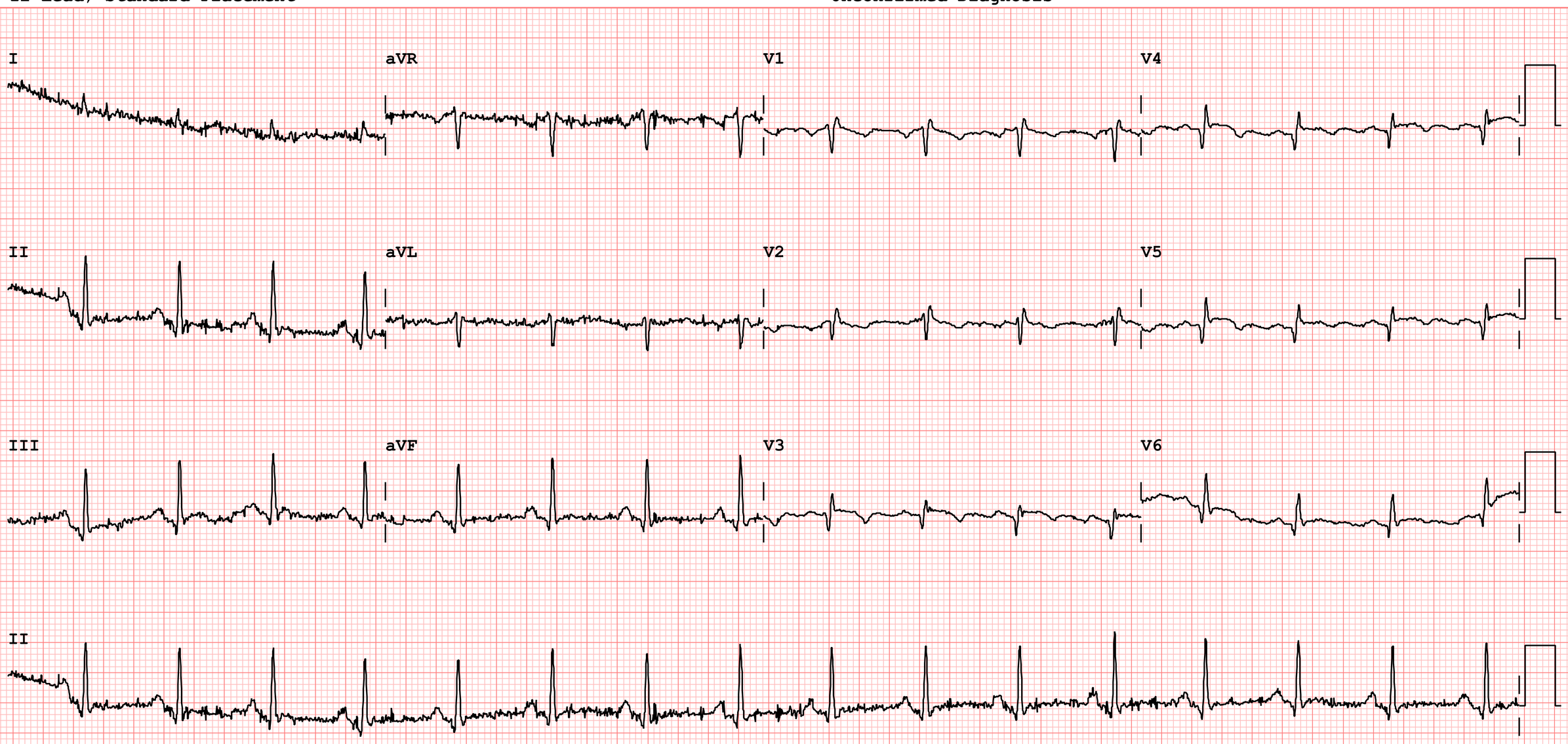
GATTU SATHYANARAYANA 14/05/2024 10:52:58

65 Years Male SRINIVASA HEART CENTRE,HNK,WGL.

Rate	97	. SINUS RHYTHM	normal P axis, V-rate 50- 99
RR	619	. PROBABLE LEFT ATRIAL ENLARGEMENT	P >50mS, <-0.10mV V1
PR	142	. INFERIOR INFARCT, OLD	Q >35mS, II III aVF
QRSD	80	. ABNORMAL LATERAL Q WAVES	Q >35mS, V5 V6 I aVL
QT	280	. PROBABLE ANTERIOR INFARCT, AGE INDETERMINATE	Q >35mS, T neg, V2-V5
QTcB	356		
QTcF	329		
--AXIS--			
P	72		
QRS	75		
T	-24		

- ABNORMAL ECG -

12 Lead; Standard Placement Unconfirmed Diagnosis



Device: Speed: 25 mm/sec Limb: 10 mm/mV Chest: 10.0 mm/mV F 60~ 0.15-150 Hz 100B CL P?